

Clinical Spectrum of Congenital Adrenal Hyperplasia due to 3-Beta-Hydroxysteroid Dehydrogenase Deficiency: A Case Series

Tahir Shaheen¹, Sommayya Aftab^{1,2}, Muhammad Nadeem Anjum³, Anjum Saeed³, Huma Arshad Cheema³

¹Department of Pediatric Endocrinology & Diabetes, The Children's Hospital & The Institute of Child Health Lahore.

²Department of Pediatric Endocrinology & Diabetes, Hameed Latif Hospital, Lahore.

³Department of Pediatric Gastroenterology & Hepatology, The Children's Hospital & The Institute of Child Health Lahore.

INTRODUCTION

- ☐ 3-beta-hydroxysteroid dehydrogenase type 2 (3βHSD₂) deficiency is a rare cause of congenital adrenal hyperplasia (CAH) in which synthesis of all active steroid hormone is impaired (Figure-1).
- ☐ Testosterone deficiency results in genital ambiguity in males (46,XY) at birth, however, females (46XX) are usually born with mild to moderate clitoromegaly.

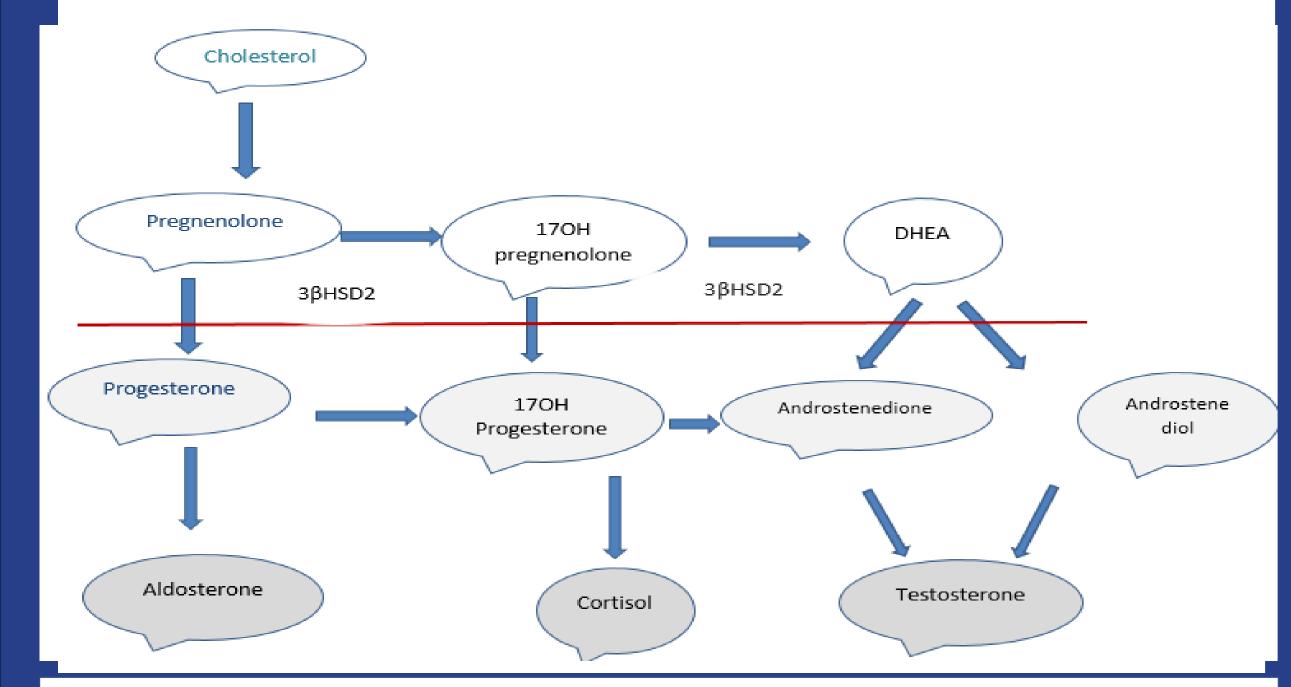

Figure 1; showing steroid hormonogenisis

AIM

☐ To determine the clinical spectrum of 3beta-hydroxysteroid dehydrogenase type 2 ($3\beta HSD_2$) deficiency.

METHODS

☐ Retrospective review of all children with genetically confirmed 3βHSD₂ presented at a tertiary care unit over a period of one year.

RESULTS

- □ Total 6 patients (4 males) from 3 different families of CAH due to 3βHSD₂ deficiency c.818_819del p.(Lys273Argfs*7) were identified.
- ☐ All born to consanguineous parents with history of sibling death in two families (F1 and F2).
- ☐ Mean age of presentation was 21 (7-45) day of life.

- ☐ Failure to thrive was the most common presenting complain (n=6), followed by recurrent vomiting (n=5) and hypoglycaemia (n=1)
- ☐ Both female presented with normal female like genitalia with suspicion of mild clitoromegaly.
- □ 2/4 male born with penoscrotal hypospadiasis along with bifid scrotum, one with mid-shaft hypospadiasis and one with normal male genitalia.

	Case 1 (F1)	Case 2 (F1)	Case 3 (F1)	Case 4 (F1)	Case 5 (F2)	Case 6 (F3)
Age of presentation (Day of life)	7	15	8	31	20	45
Gender rear up at presentation	Female	Male	Male	Female	Male	Male
Presenting complaints	Vomiting FTT	Hypoglycaemia FTT	Vomiting FTT	Vomiting FTT	Vomiting FTT	Vomiting, FTT
Affected siblings	5	5	5	5	2	
Genital scoring Prader/EMS scoring	1 mild clitoromegaly	10 mid-shaft hypospadiasis	12 normal male	1 mild clitoromega ly		2 microphallus, bifid fold, opening in perineum, gonads in folds
Karyotype	46,XX	46,XY	46,XY	46,XX	6,XY	46,XY
USS	Uterus + Ovaries+ Testes –	Testes +(scrotum) Uterus - Ovaries-	Testes +(scrotum) Uterus - Ovaries-	Uterus + Ovaries+ Testes -	Testes +(scrotum) Uterus - Ovaries-	Testes +(scrotum) Uterus - Ovaries-
Hyponatremia	Yes	Yes	No	Yes	Yes	Yes
Hyperkalemia	Yes	Yes	Yes	Yes	Yes	Yes
17-OH P (nmol/l)	63	56	252	762	45	968
DHEAS	13	08	15	15	09	13
Renin	128	180	150	500	350	500

CONCLUSION

- **CAH** patients due to 3βHSD₂ deficiency can present with normal male or female genitalia.
- ☐ We need to have a strong suspicion of it in the region increased consanguinity and no screening tests, to avoid preventable deaths due to this variant.

REFERENCES

Morel Y, Roucher F, Plotton I, Simard J, Coll M. 3β-hydroxysteroid dehydrogenase deficiency. InGenetic steroid disorders 2014 Jan 1 (pp. 99-110). Academic Press.

Al Alawi AM, Nordenström A, Falhammar H. Clinical perspectives in congenital adrenal hyperplasia due to 3β-hydroxysteroid dehydrogenase type 2 deficiency. Endocrine. 2019 Mar 15;63(3):407-21.

Bromińska B, Komarowksa H, Ruchała M. Congenital adrenal hyperplasia due to 3-betahydroxysteroid dehydrogenase deficiency. In22nd European Congress of Endocrinology 2020 Aug 21 (Vol. 70). BioScientifica.

Contact details:

Email: tahir.shaheen@Hotmail.com Phone: +92 333 8225644

