

LMS-based reference charts for testicular volume in Dutch children and adolescents

Sjoerd D. Joustra^{1,2*}, Evelyn M. van der Plas^{3*}, Joery Goede³, Wilma Oostdijk¹, Henriette A. Delemarre - van de Waal¹, Wilfried W.M. Hack³, Stef van Buuren^{4,5}, Jan M. Wit¹

¹Department of Peditatrics and ²Endocrinology and Metabolism, Leiden University Medical Center, Leiden. ³Department of Pediatrics, Medical Centre Alkmaar, Alkmaar, the Netherlands. ⁴Netherlands Organisation for Applied Scientific Research TNO, Leiden, the Netherlands. ⁵Department of Methodology and Statistics, University of Utrecht, Utrecht, the Netherlands. Correspondence: sdjoustra@lumc.nl

Introduction

Measurement of testicular volume

- Basis for assessing delay or advance in onset of male puberty
- Macro-/microochidism associated with genetic defects, pituitary disease, testicular pathology

Techniques

- Prader orchidometer: practical but overestimates true volume
- Ultrasonography: gold standard

Problem

- Testicular volume changes with age until adulthood
- No reference data that allow calculation of SD scores (LMS-curves) are available

Results

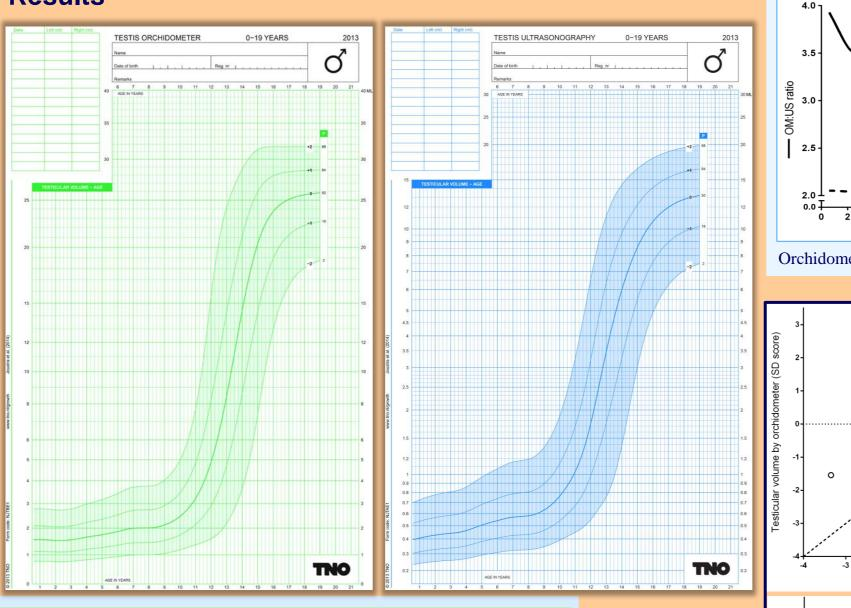

Discussion

Methods

Cohort*

- 769 healthy Dutch boys, age 0.5-19.0 years
- Cross-sectional measurement by one physician
- Prader orchidometer: volumes in between beads or >25 mL were estimated
- Ultrasonography: $\pi/6 \cdot \text{length} \cdot \text{width} \cdot \text{heigh}$

Statistical method

- Distribution summarized by 3 age-dep. smooth curves
- L: skewness, M: median, S: coefficient of variation

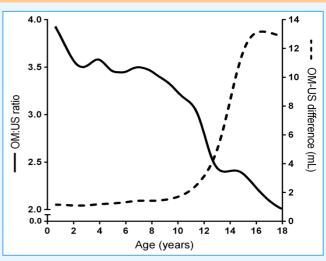

Orchidometer overestimates testicular volume

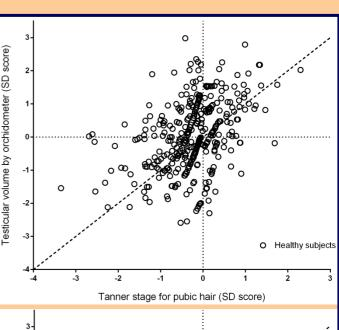

Advantages of these curves

- Calculation of SD scores using LMS-tables (not displayed)
- Follow-up of testicular volume
- Evaluation of Sertoli cell function vs. Leydig cell function

Concluding remarks

- Ultrasonography is more reliable than orchidometer
- Normal onset of puberty: 4 mL (Prader) or 1.4 mL (US) between 9.0-14.0yr
- Curves can also be used for (young to middle-aged) adults
- Prader orchidometer cannot be used to diagonse macroorchidism in adults

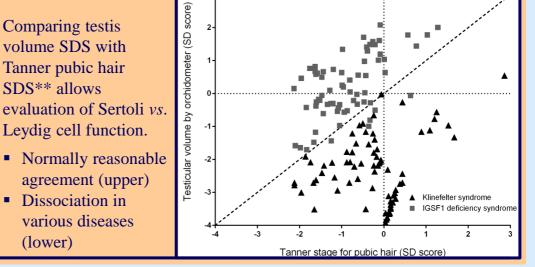



* Data from this cohort were previously presented in Horm Res Paediatr. 2011;76:56-64 ** Stat Methods Med Res 2013;23:346-368