

Screening of PROP-1, LHX2 and POU1F1 mutations in patients

with ectopic posterior pituitary gland

Hüseyin Anıl Korkmaz¹, Utku Karaarslan², Cenk Erarslan³, Dinçer Atila⁴, Filiz Hazan⁵, Vatan Barışık⁶, Emine Sevcan Ata⁷, Ozdal Etlik⁸, Melek Yıldız¹, Behzat Özkan¹

¹ Pediatric Endocrinology Clinic, Dr.Behcet Uz Children Disease and Surgery Training and Research Hospital, Izmir, Turkey. ²Pediatrics Clinic, Dokuz Eylul University, Izmir, Turkey. ³Department of Radiology, Ege University Medical School, Izmir, Turkey. 4 Division of Familiy Medicine, Bahçesaray State Hospital, Van, Turkey. 5Department of Medical Genetics, Dr. Behcet Uz Children Disease and Surgery Training and Research Hospital, Izmir, Turkey. 6Department of Medical Genetics, Dr. Behcet Uz Children Disease and Surgery Training and Research Hospital, Izmir, Turkey. 6Department of Medical Genetics, Dr. Behcet Uz Children Disease and Surgery Training and Research Hospital, Izmir, Turkey. 6Department of Medical Genetics, Dr. Behcet Uz Children Disease and Surgery Training and Research Hospital, Izmir, Turkey. 6Department of Medical Genetics, Dr. Behcet Uz Children Disease and Surgery Training and Research Hospital, Izmir, Turkey. 6Department of Medical Genetics, Dr. Behcet Uz Children Disease and Surgery Training and Research Hospital, Izmir, Turkey. 6Department of Medical Genetics, Dr. Behcet Uz Children Disease and Surgery Training and Research Hospital, Izmir, Turkey. 8Department of Medical Genetics, Dr. Behcet Uz Children Disease and Surgery Training and Research Hospital, Izmir, Turkey. 8Department of Medical Genetics, Dr. Behcet Uz Children Disease and Surgery Training and Research Hospital, Izmir, Turkey. 8Department of Medical Genetics, Dr. Behcet Uz Children Disease and Surgery Training and Research Hospital, Izmir, Turkey. 8Department of Medical Genetics, Dr. Behcet Uz Children Disease and Surgery Training and Research Hospital, Izmir, Turkey. 8Department of Medical Genetics, Dr. Behcet Uz Children Disease and Surgery Training and Research Hospital, Dr. Behcet Uz Children Disease and Surgery Training and Research Hospital, Dr. Behcet Uz Children Disease and Surgery Training and Research Hospital, Dr. Behcet Uz Children Disease and Surgery Training and Research Hospital, Dr. Behcet Uz Children Disease and Surgery Training and Research Hospital, Dr. Behcet Uz Children Disease and Surgery Training and Research Behcet Uz Children Disease and Dr. Behcet Uz Children Disease and Dr. Behcet Uz Children Disease and Dr. Behcet Uz Children D of Internal Medicine, Metropol Medicine Center, Izmir, Turkey. ⁷Department of Radiology, Uşak State Hospital, Uşak, Turkey. ⁸BURC Molecular Diagnostic Laboratories, Istanbul, Turkey

Introduction:

Ectopic posterior pituitary gland (EPP) is characterized by an abnormal pituitary stalk and hypoplasia of the anterior hypophysis. The genetic mechanisms involved in the development of EPP remain uncertain. The aim of this study is to determine whether mutations in the three genes, PROP-1, LHX2, and POU1F1, are associated with the risk for and the characteristics of EPP.

Methods:

In the Endocrinology Outpatient Clinic of Dr. Behcet Uz Children's Hospital, 27 patients with EPP were submitted to sequencing analyses of the PROP-1, LHX2, and POU1F1 genes.

Results:

Growth hormone, thyrotropin, corticotropin, gonadotropin, and vasopressin deficiency were observed in 22 (81.5%), 23 (85.2%), 17 (63%), 14 (51.9%), two (7.4%) patients. Thirteen patients (48.1%) presented with hyperprolactinemia. Fourteen patients (51%) had a history of birth dystocia, and 12 cases (42.1%) had a history of breech presentation. Central nervous system abnormalities in EPP patients included five cases with corpus callosum agenesis, one case with schizencephaly, and one case with Chiari type 1 malformation. We identified a homozygous p.S109* mutation in exon 2 in one male patient with EPP and two different PROP1 gene polymorphisms (A142T or c.109+3 G>A polymorphism) in thirteen patients.

Table-1. Reseline characteristics of natients with Ectopic posterior nituitary gland

	(n=27)
Median Age at Diagnosis, y (IQR) *	8,5(4,5)
Male/Female	15/12
Number of patients who had Caesarean	15(%55)
Delivery (%)†	
Number of patients who had Breech	12(%44)
Presentation (%)†	
Number patients with difficult Birth (%)†	14(%51)
Median Weight, kg (IQR)*	18 (8)
Median Weight SDS (IQR) *	-2,4(2,3)
Height (cm)**	110 ± 18
Height SDS*	-3,2 (1,4)
BMI**	$16,3 \pm 3,3$
BMI SDS*	-0,34 (1,6)
Height Age*	5,1 (3)
Bone Age*	5 (4)
Height Velocity*	3(1,4)
Height Velocity SDS**	-2,7 (1,7)
Target Height**	163 ± 7,6
Target Height SDS*	-1,1 (0,6)
IGF-1*	25(12)
IGF-1 SDS*	-2,2 (0,7)
IGFBP-3*	1300 (930)
IGFBP-3 SDS*	-2,6 (1,5)

^{*} Data are presented as median(interquartile range) ** Data are presented as mean ± standard deviation

† Data are presented as number (percentege)

BMI: Body mass index, IGF: Insulin-like growth factor-1, IGFBP-3: Insulin-like growth factor-binding protein-3



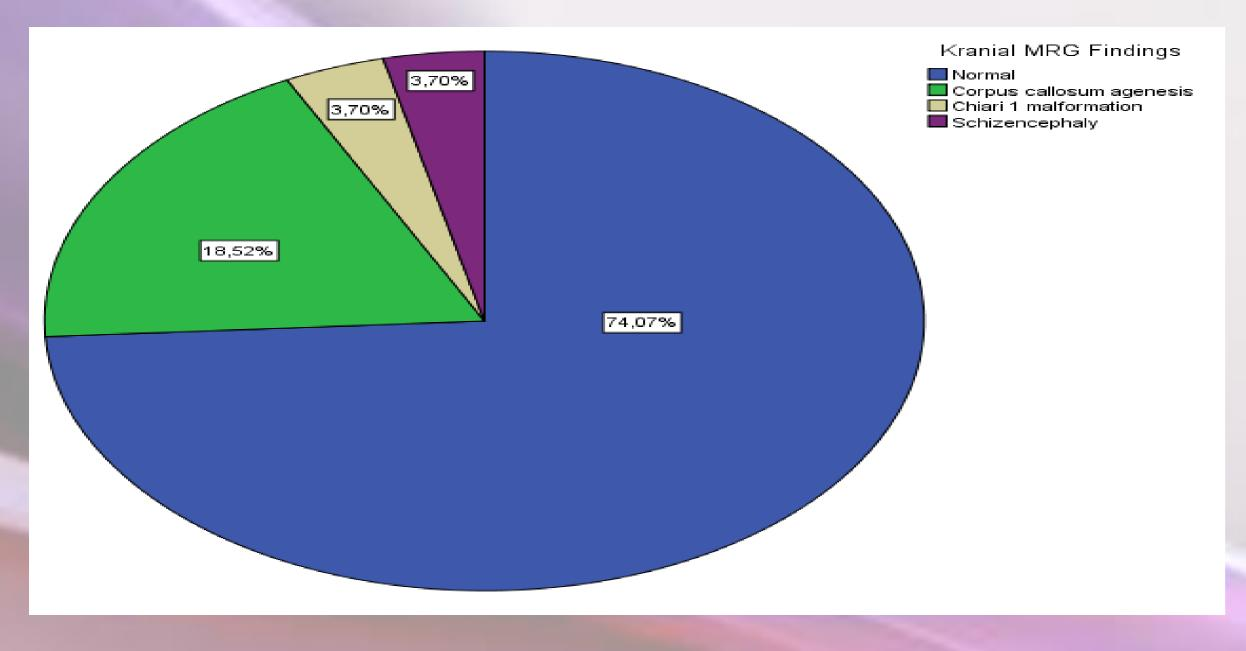

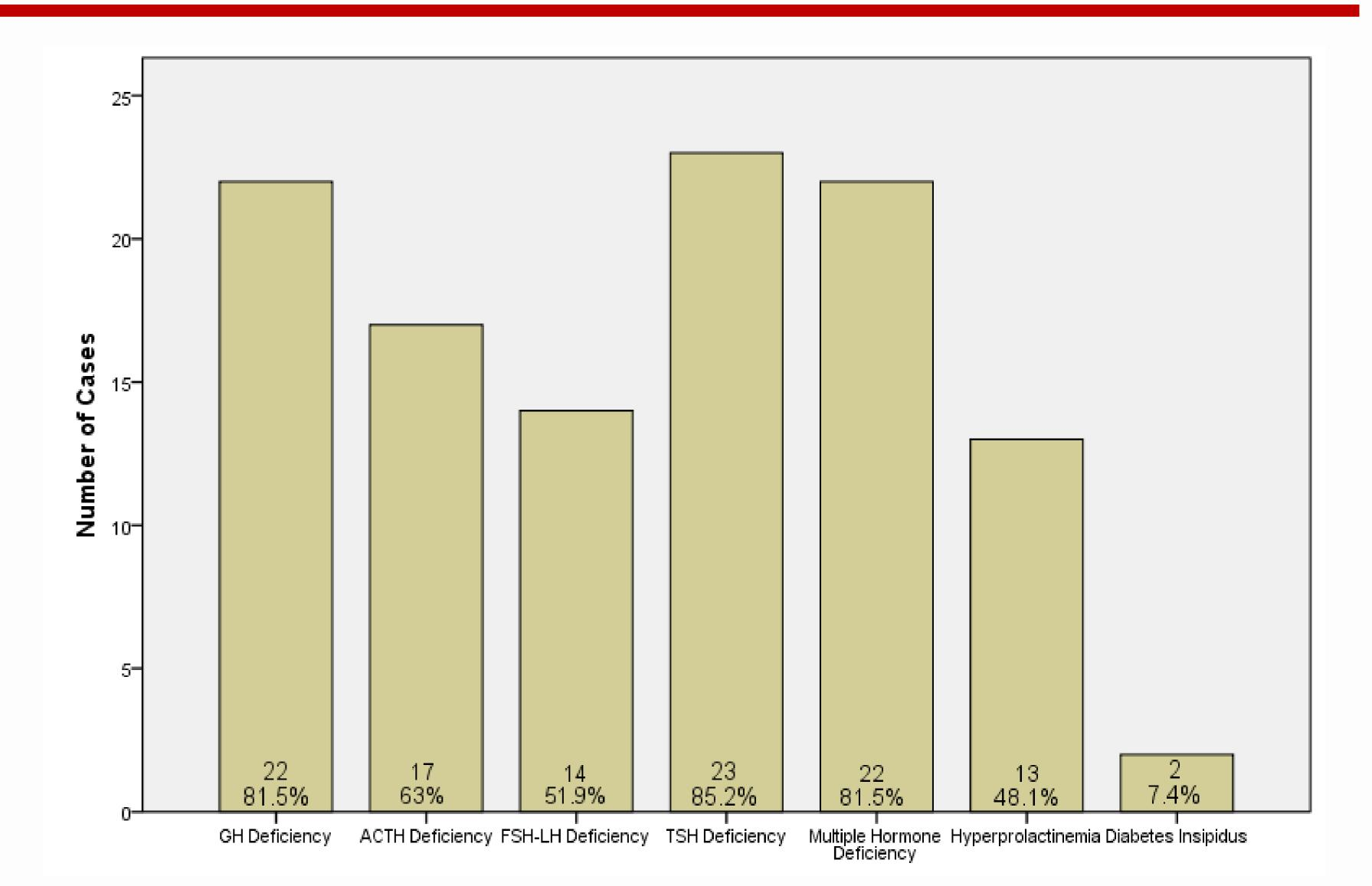

Figure 2: Pituitary hormonal deficits in patients with ectopic posterior pituitary gland

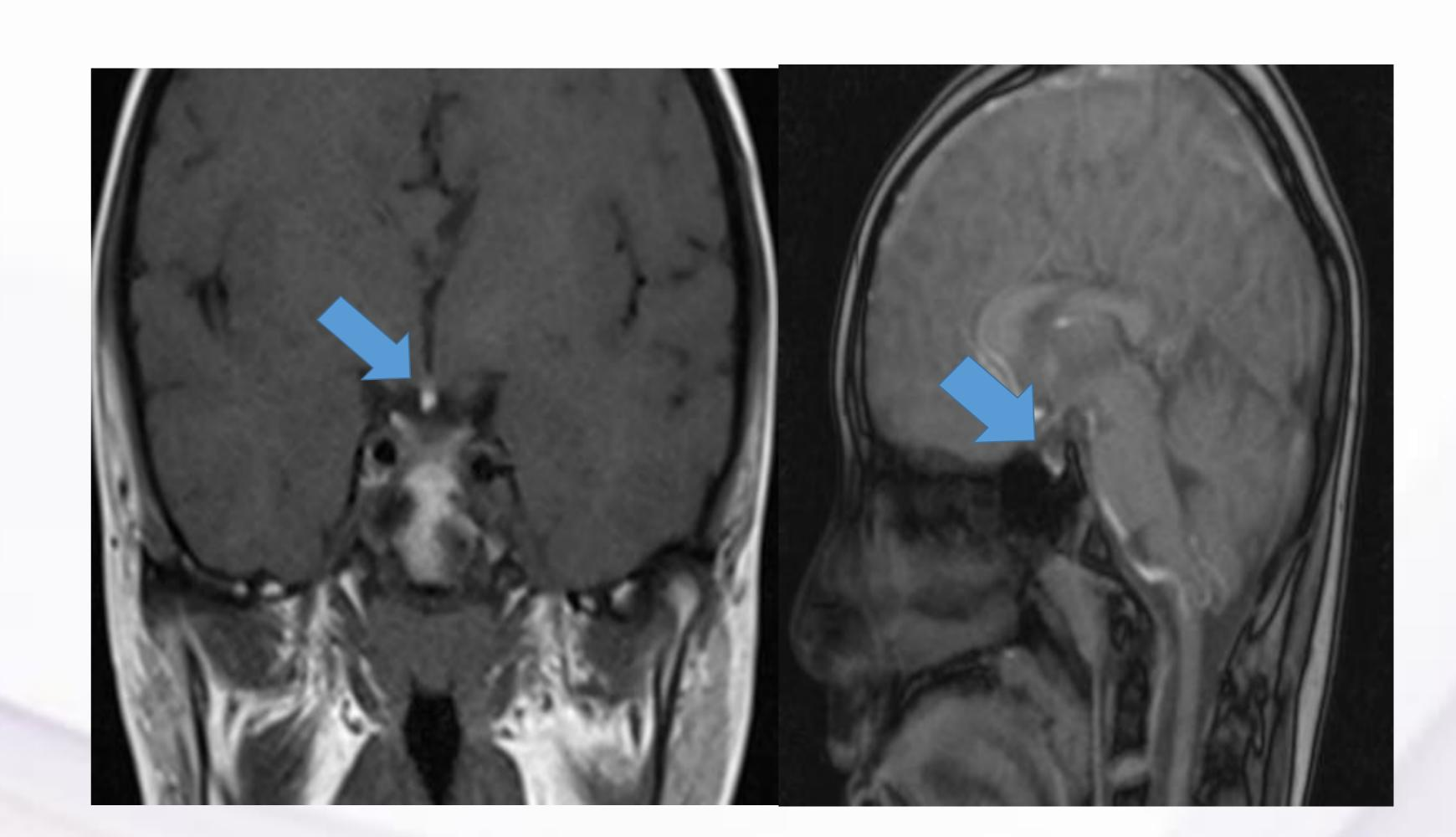

Figure 3: Ectopic posterior pituitary gland of magnetic resonance imaging in two cases

Conclusions:

We performed mutational analysis of the PROP-1, LHX2, and POU1F1 genes in a cohort of 27 patients with EPP. In thirteen patients with EPP, we identified two different PROP1 gene polymorphisms (A142T or c.109+3 G>A polymorphism) and found a homozygous p.S109* mutation in the second exon. However, we found no mutations in the LHX2 and POU1F1 genes.

We found PROP-1 gene abnormalities in 37% of patients with EPP. The results of this study further indicated that rare gene variants in patients with EPP could provide novel insights into the development of the pituitary gland. Further studies of PROP-1 gene variants and clinical EPP cases are needed to explore genetic disorders involving hypothalamic-pituitary abnormalities.

Figure 1: Brain magnetic resonance imaging findings in patients with ectopic posterior pituitary gland



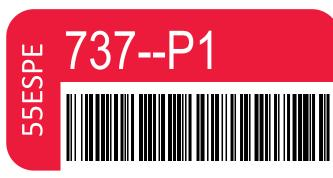

Pituitary and Neuroendocrinology DOI: 10.3252/pso.eu.55ESPE.2016

