A de novo missense mutation in the 4th zinc finger of the WT1 gene causes 46,XY and 46,XX DSD in two sibs

Rita Bertalan MD PhD¹, Balázs Gellén MD PhD², Caroline Eozenou PhD³, Kenneth McElreavey PhD³, Anu Bashamboo PhD³ ¹ Semmelweis University, Budapest, Hungary, ² University of Szeged, Szeged, Hungary, ³ Insitut Pasteur, Paris, France

Sister 46,XX ovotesticular DSD

- Hungarian girl born with Prader IV intersex genitals
- Karyotype: 46,XX, SRY-negative
- Hormonal androgen levels were elevated and congenital adrenal hyperplasia was excluded.
- At three months of age explorative laparotomy identified a uterus and two macroscopically undifferentiated gonads.
- Histology identified testicular tissue in both gonads.
- At six months of age she had a feminization genitoplasty.
- At age of 12 revealed ovotestis in both she underwent



- Her brother was born 14 years later.
- At birth: male external genitalia, but testes were not palpable
- Emergency surgery for a diaphragmatic hernia
- Karyotype was 46,XY, SRY positive
- At 2 years of age laparoscopy:
 - a rudimentary testis on the right side.
 - orchidectomy was performed on the left side
- Histology: not find any testicular tissue only pieces of funiculus spermaticus and epididymis tissue

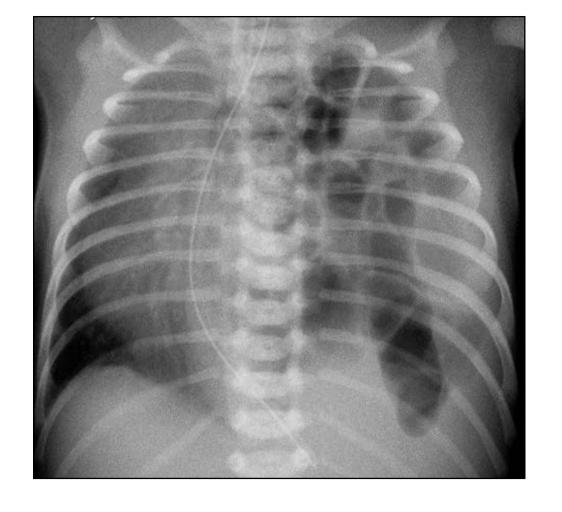

a bilateral gonadectomy and histological examination gonads

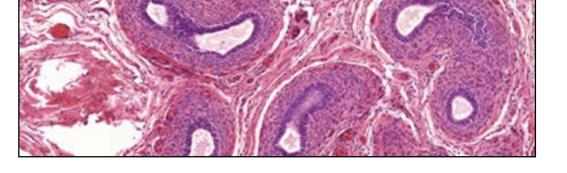

- At age 9 his FSH: 0.6 IU/L, LH < 0.11 IU/L, Te < 0.43 nmol/L, E2 < 92 pmol/l hormone levels were in prepubertal range

A de novo missense heterozygote mutation of the highly conserved fourth zinc-finger of WT1 (Wilms' Tumor Suppressor 1) (p.Arg495Gly) was revealed by exome sequencing in both sibs.

Normal ploidy was established by qPCR. There were no other potentially pathogenic mutations in known sex-determining genes.

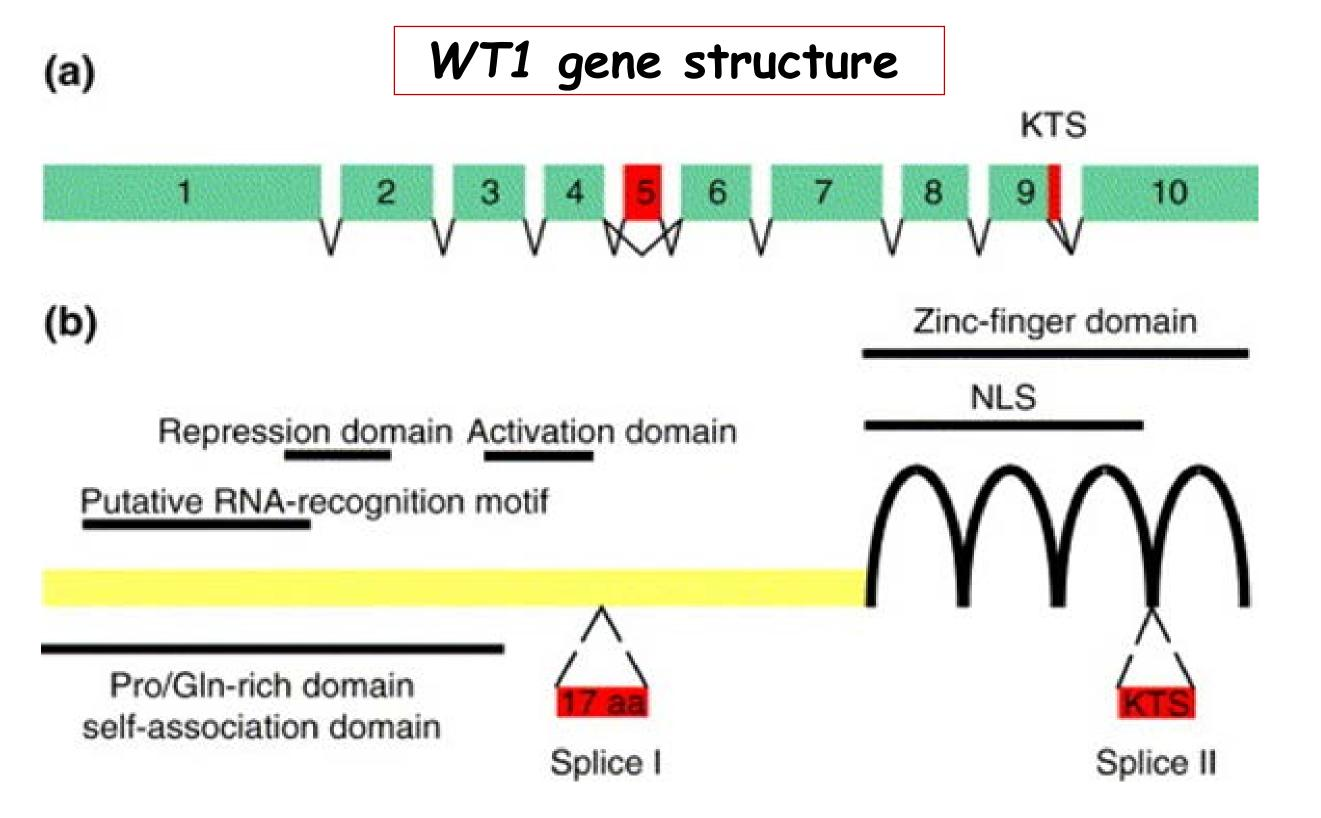

WT1 gene mutations

In the human:

- Heterozygous gene deletions: WAGR syndrome Wilms' tumor, anirida, genitourinary anomalies, and intellectual disability (1)
- Heterozygous missense mutations:

Denys-Drash syndrome: gonadal dysgenesis, nephropathy, and Wilms' tumor(2,3)

Meacham syndrome: congenital diaphragmatic abnormalities, genital defects and cardiac malformations (4)

Donor splice site mutations at the exon 9 (with a change in the ratio of the KTS+/KTS- ratios): Frasier syndrome: cryptophthalmos, syndactyly, and abnormalities of the genitalia and urinary tract (5)

Gonadal dysgenesis had been associated with the 46,XY, Eozenou has identified first time the same mutation in WT1, associated with 46,XX TDSD (6)

Englert et al., 1998, Trends in Biochemical Science

Differentation of the gonads and WT1

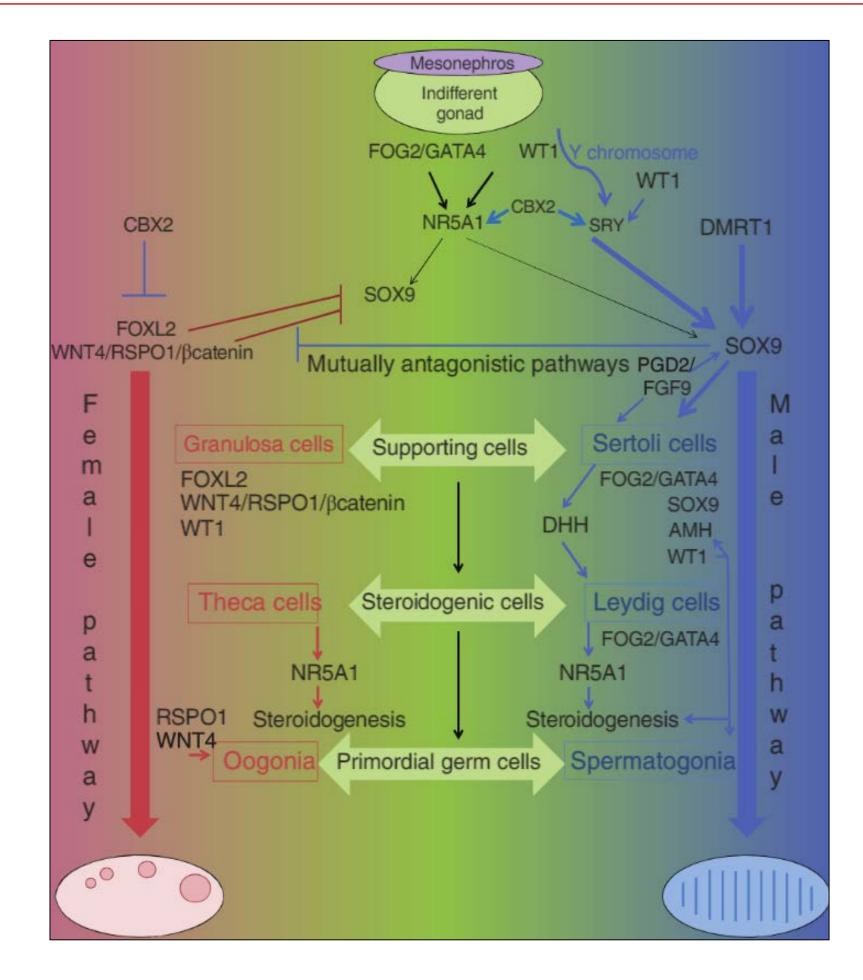

Bashamboo et al., 2017, Clin Genet

Genesis of the diaphragm and WT1

Congenital diaphragmatic hernia (CDH) is a common class of congenital birth defects, which is associated with significant morbidity and mortality due to associated pulmonary hypoplasia, pulmonary hypertension and heart failure.

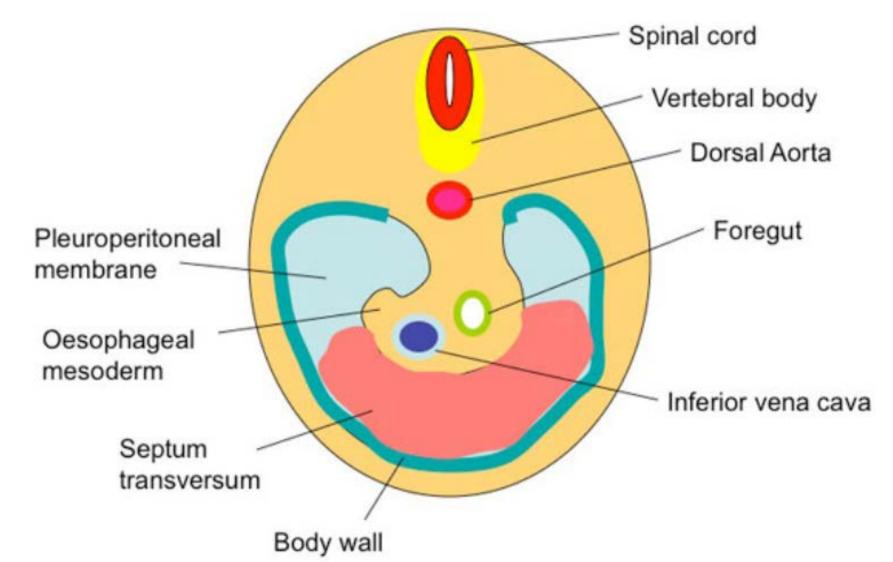

https://embryology.med.unsw.edu.au/embryology/index.php/File:Diaphragm_components.jpg

The transient pleuroperitoneal fold arise from the posterior body wall, and appears in late week 4 and is present until week 6. The affected genes identified in CDH patients include transcription factors, such as GATA4, ZFPM2, NR2F2 and WT1 and signaling pathway components, including members of the retinoic acid pathway (8).

Two different isoforms of WT1 (+KTS and -KTS) have distinct functions during gonad development. The -KTS isoform binds the promoter of SRY and NR5A1 whilst +KTS binds RNA and increases the stability of SRY transcript (7).

Conclusion I

This is the first time that mutation has been identified in the last zing finger of WT1, in a girl with ovotesticular DSD and her brother with 46,XY gonadal dysgenesis and hernia diaphragmatic.

Conclusion II

These cases confirm that mutations involving WT1 can impact on the development of both the testis and the ovary and that WT1 mutations can result in Meacham syndrome

References:

222--Р1

1. Gessler et al., 1989, Am J Hum Genet 2. Drash et al., 1970, Pediat 3. Niaudet and Gubler, 2006, Pediatr Nephrol

Rita Bertalan

4. Suri et al., 2007, Am J Med Genet A 5. Barbaux et al., 1997, Nat Genet. 6. Eozenou et al., DOI: 10.3252/pso.eu.55ESPE.2016 7. Bandiera et al., 2015, Mol and Cell Endo 8. Merrell and Kardon, 2013, FEBS Journal

