

# Ganglioneuroma presenting as an Adrenal Incidentaloma in a 10-year-old boy-a rare entity!

Meghna Chawla-<sup>1</sup>, Sameer Sonar-<sup>2</sup>, Tushar Deshpande-<sup>3</sup> <sup>1-</sup>Consultant Paediatric Endocrinologist, Ruby Hall Clinic & Assistant Professor, Maharashtra University of Health Sciences <sup>2-</sup>Director-Nuclear Medicine & PET CT, Ruby Hall Clinic <sup>3-</sup>Assistant Professor, SKN Medical College Pune, Maharashtra, INDIA



Ganglioneuromas are a rare benign tumors arising from the neural crest cells. It is extremely rare to find them arising from the adrenal gland especially in children



### 10 year old boy excessive weight gain noticed since the age of 2 years, Sleep apnea was associated Family history of obesity present No acanthosis nigricans / polydactyly / dysmorphic features Systemic examination - WNL

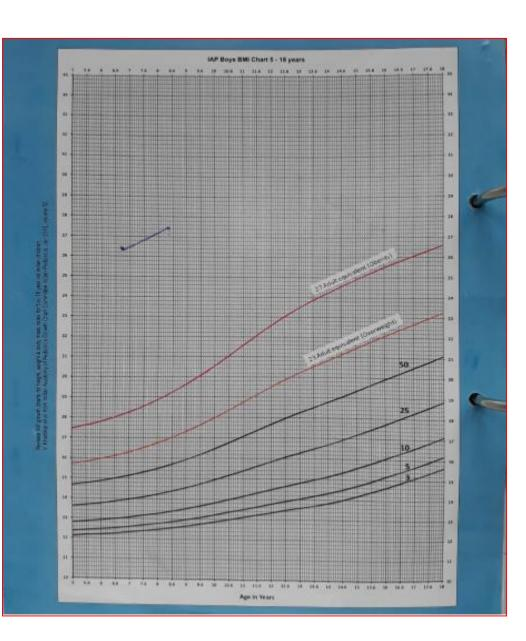

#### Ultrasound abdomen-

INCIDENTAL finding of a right sided adrenal tumor measuring 6 x 3cm.

- HOMA-IR-1.61
- Overnight Dexamethasone suppression test- 8:00AM
  S Cortisol < 1.0microgm/dl</li>
- Serum DHEAS 51.06 microgm/dl ( N- 24.4-209.7)
- S. Aldosterone- 42 ng/dl (N-17-154ng/dl)
- 24 hour Urinary VMA- 0.89 mg/day (N- 15mg/day)
- Urine metanephrine- slightly raised
  154.05microgm/day (N- 5-113 microgm/day)
- Plasma metanephrine 38.60 pg/ml (N- <180)

# SPECIALISED INVESTIGTIONS

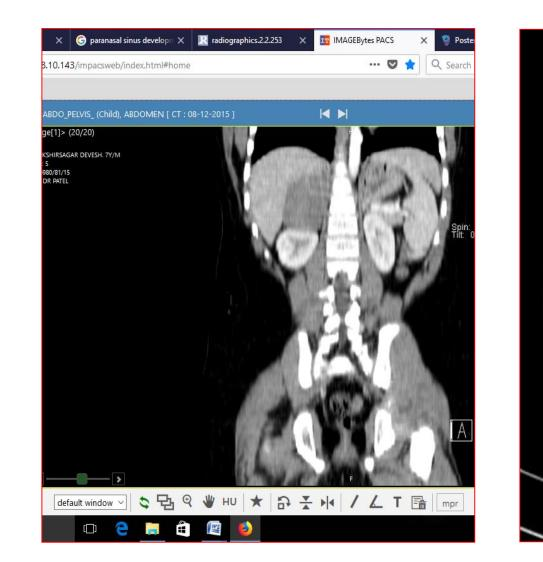

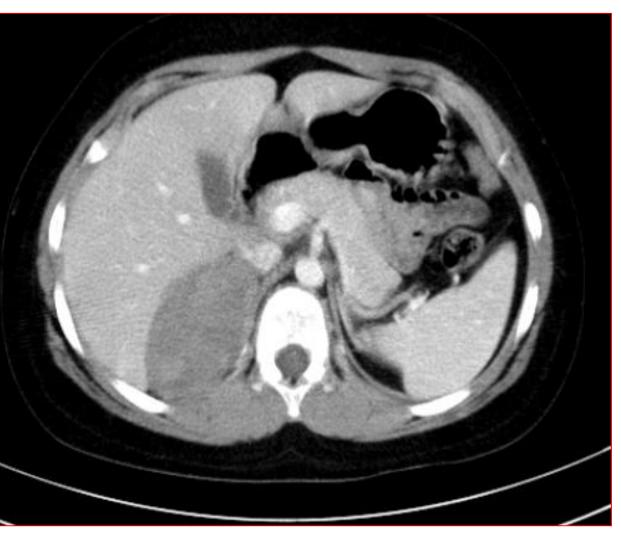

Coronal CT imagesAxial image showingshowing Mass lesionheterogeneousin right suprarenalenhancementlocationon contrast

MIBG Scan-0.5mCi/131 MIBG was injected IV followed by

static images acquired after 24 and 48hours

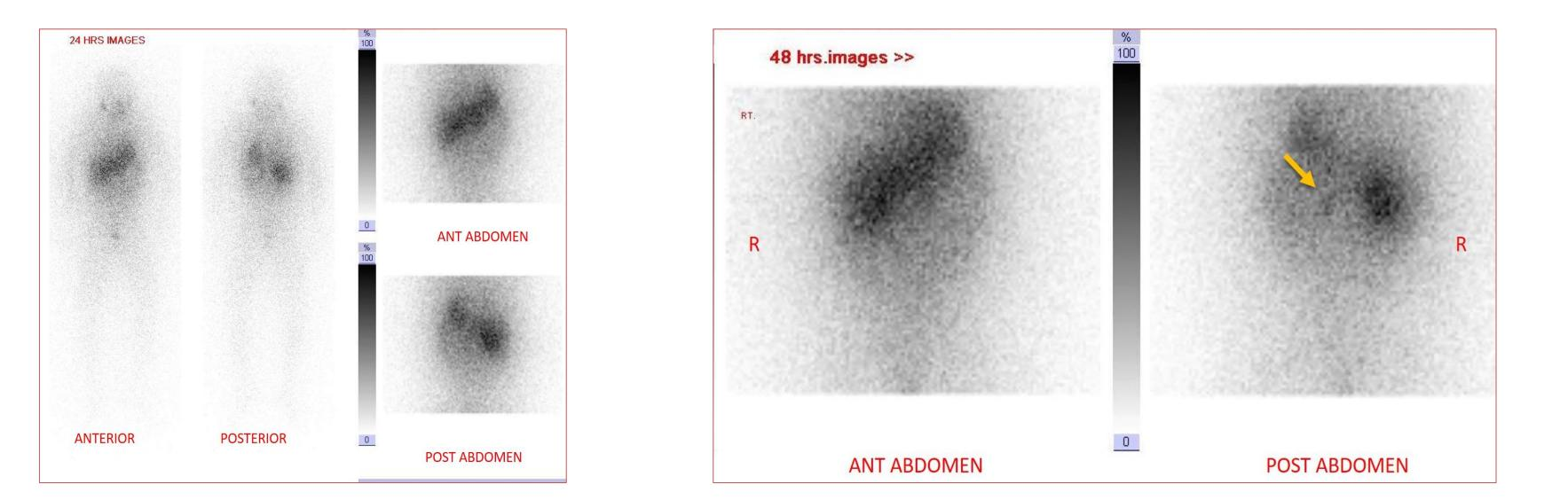

#### Suggesting MIBG avid neuroendocrine tissue

Right Adrenalectomy, after adequate preparation with alpha and beta blockers, considering pheochromocytoma as a close differential was performed. A highly vascular tumor measuring 6 x 4 x 5 cm of the right adrenal gland

#### with adhesions to the IVC was found intraoperative and excised.

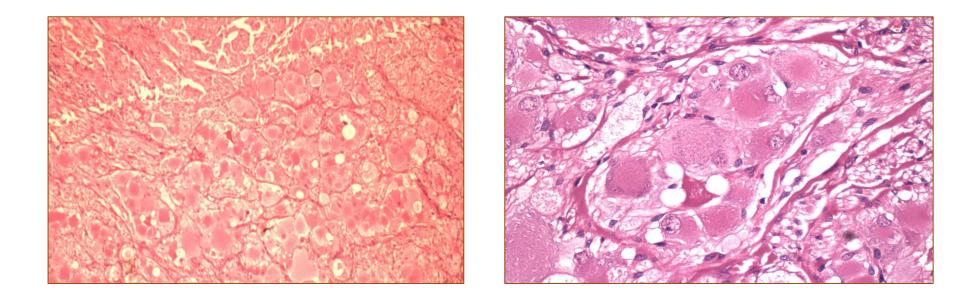

## Histo-pathological examination-Ganglioneuroma

#### *Follow-up:* no recurrence since last 18months

#### **Prognosis:** is excellent following surgical removal

The authors declare no conflict of interest



