

Delayed diagnosis of a patient with Antley-Bixler Syndrome

Tarik Kirkgoz¹, Serpil Bas¹, Zehra Yavas Abali ¹, Serap Turan¹, Abdullah Bereket¹, Tulay Guran¹

¹Marmara University School of Medicine, Department of Paediatric Endocrinology and Diabetes, Istanbul, Turkey

Disclosure: The authors have nothing to disclose

P3-P30

Objective:

Antley-Bixler syndrome Type 1 (ABS1) is a rare form of craniosynostosis characterized by multiple craniofacial dysmorphic features, radio-humeral synostosis and urogenital abnormalities due to P450 oxidoreductase (POR) gene mutations. ABS is also associated with adrenal failure gonadal which sometimes and are underrecognized due to predominance of skeletal findings in various clinics. We report a female patient with very characteristic skeletal and facial features of ABS due to a homozygous POR mutation. Her diagnosis has been established while evaluating the etiology of primary amenorrhea at 16 years of age.

Case Report:

A sixteen years old girl was referred to our clinic for primary amenorrhea. She was born to parents from close villages at 39 weeks gestation with a birth weight of 3400 gr. The pregnancy was normal, and no virilization of the mother was mentioned. She was diagnosed with nephrolcalcinosis in 2008 and recurrent urinary tract infections were presentation, noted. At dysmorphism including retro-micrognathia, high arched palate, and low-set deformed ears (Picture 1) and multiple skeletal abnormalities such as bilateral radiohumeral synostosis, hallux longus, arachnondactyly, shortening of the fourth metatarsal bones, pes planus, kyphoscoliosis, bilateral elbow dysplasia, were observed (Picture 2). Laboratory investigations showed high FSH (21.5 mIU/ml), LH (12.6 mIU/ml) and progesterone (38.9 ng/ml) levels, and, normal thyroid function test with lownormal sodium (135 mmol/L) and normal potassium (4.5 mmol/L) levels. Ultrasonography revealed normal uterus and ovaries but 6 mm neprocalcinosis in the right kidney. High dose synacthen test revealed an exaggerated 17hydroxyprogesterone, progesterone and a blunted cortisol Urinary steroid profiling response. gas chromatography-mass spectrometry (GC-MS) revealed a unique steroid metabolome suggestive of POR deficiency (Picture 3). Hydrocortisone and combined estrogen and progesterone treatments were initiated. POR gene sequencing revealed a homozygous c.859G>C (p.A287P) mutation (Fluck CE, et al. Nat Genet. 2004;36:228-30).

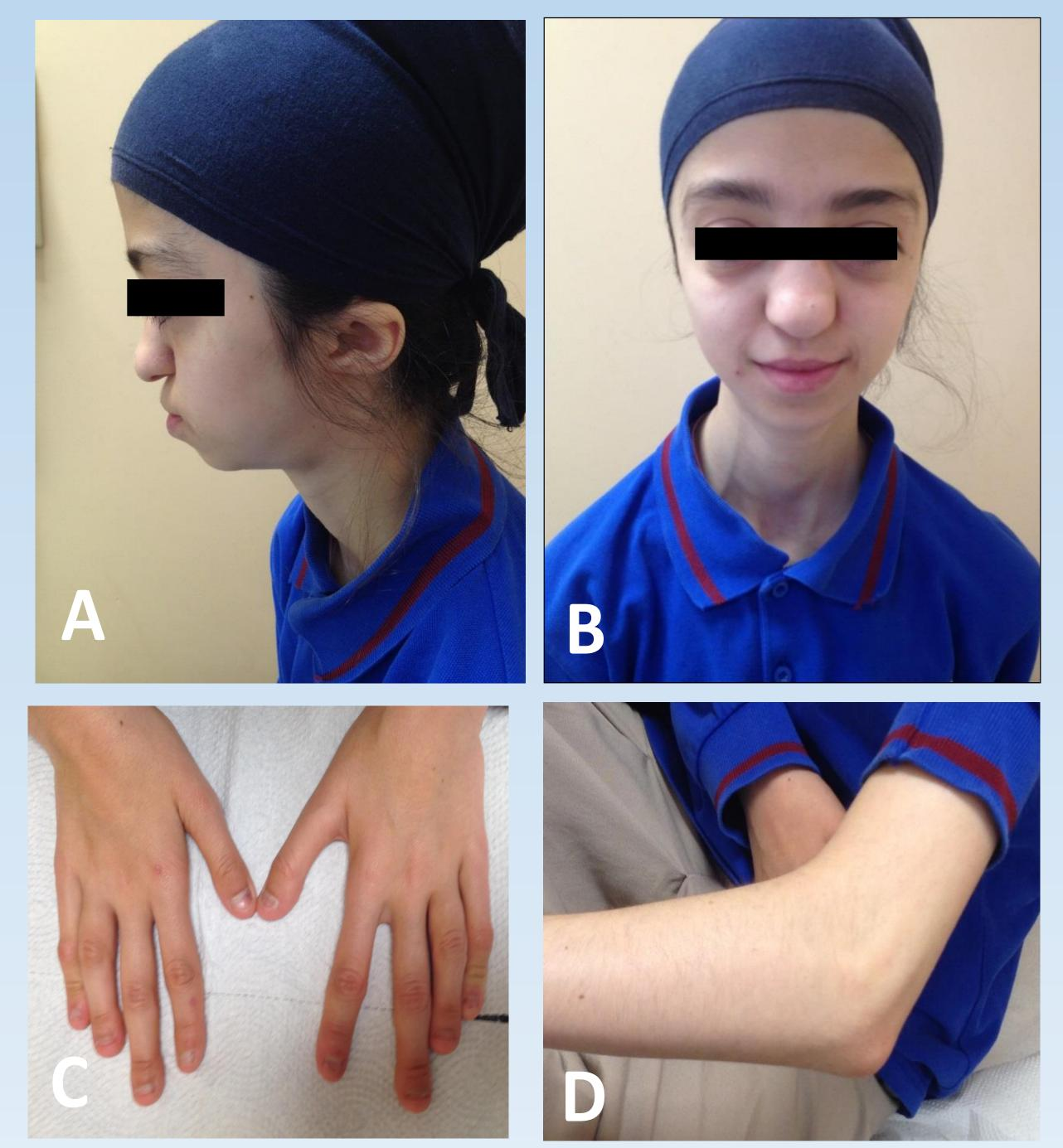

Picture 1. A – B) Lateral and front views of patient, **C)** Arachnodatyly, shortening of the fourth metatarsal bones **D)** Radio-humeral synostosis

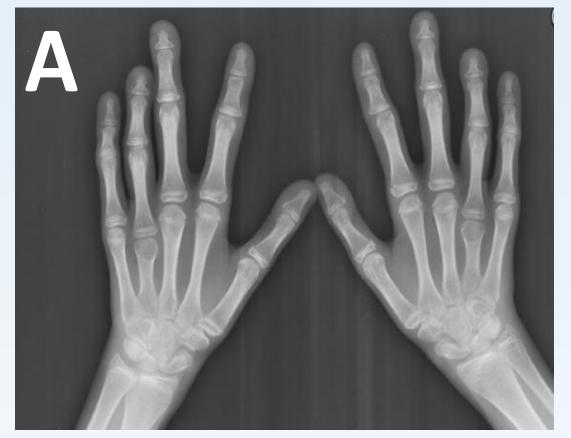

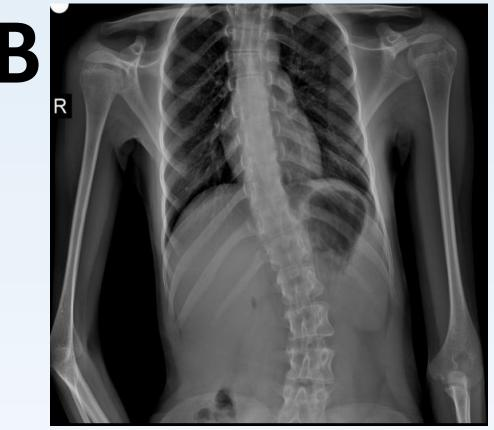

Picture 2.A) Hypoplasia of 3.rd and 4.th distal phalanxes, dysplasia of 5. middle phalanx, shortening of bilateral 4. metacarpals, **B)** Kyphoscoliosis

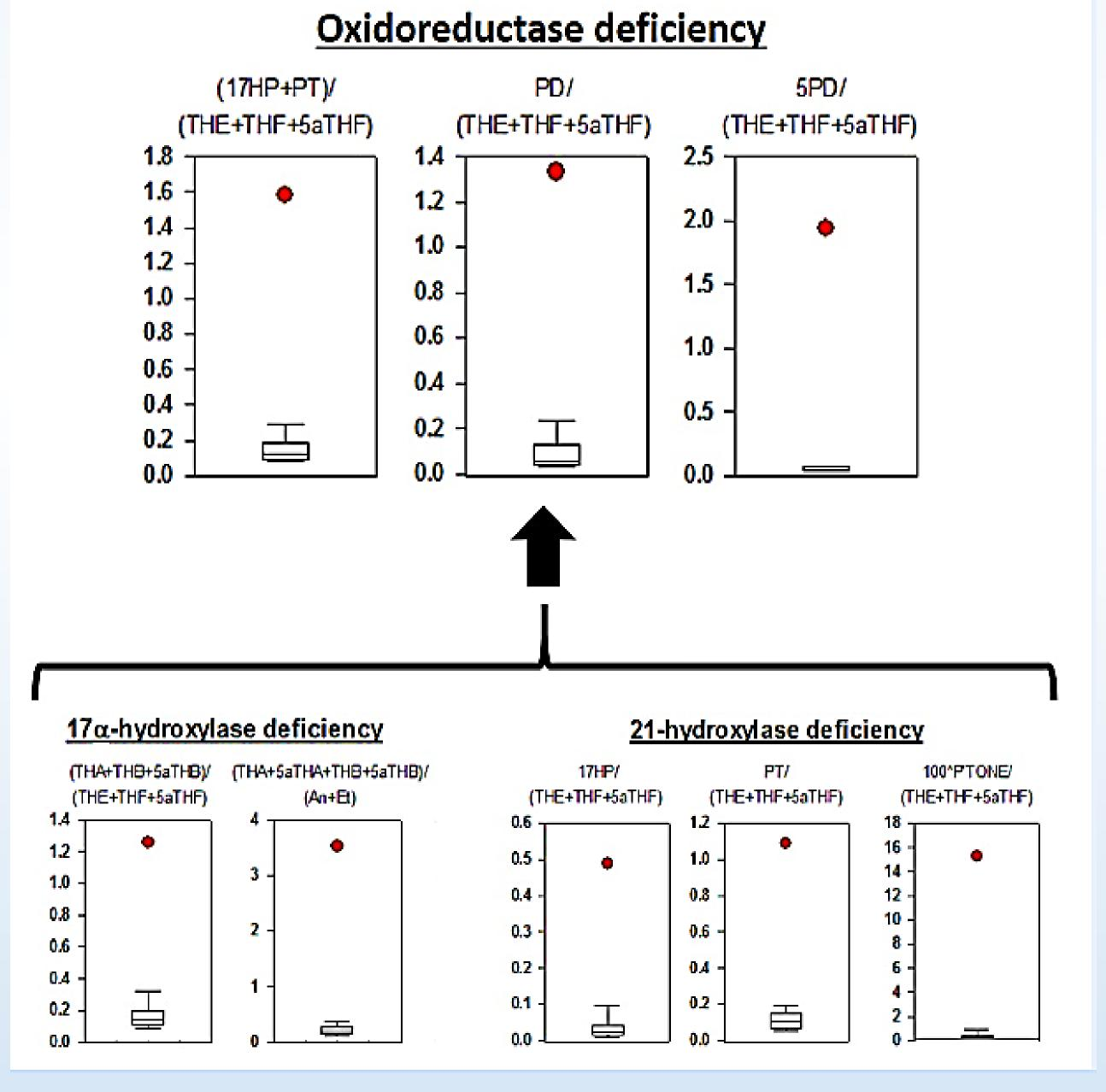

Picture 3. Urine steroid profiling by gas chromatography—mass spectrometry showing low excretion of glucocorticoid and androgenic metabolites

Conclusion:

ABS should be kept in mind in the differential diagnosis of skeletal dysplasia. Impaired adrenal and gonadal steroidogenesis are important considerations for the clinicians dealing with ABS for early diagnosis and treatment.

Acknowledgement: GC-MS work has been done in Wiebke Arlt's lab.









