

Central Precocious Puberty Appeared in Infancy Period in a Patient of Sotos Syndrome



Tuğba Çetin1, Serdar Ceylaner2, Zeynep Şıklar1, and Merih Berberoğlu1

1 Ankara University School of Medicine, Department of Pediatric Endocrinology, Ankara 2 Intergen Genetic Center, Ankara

Background: Sotos syndrome is a rare syndrome; with distinctive clinical findings include typical facial appearance, learning disability; and overgrowth. Advanced bone age can be detected in some cases while precocious puberty reported only in two cases until now.

Case:

•A 6,5 months of age male infant admitted to clinic with neuromotor delay and macrogenitalia. He was second child of unrelated healthy parents, and birthweight was 4200g. In physical examination: height: 81 cm (HSDS: +5,6), weight: 10.5 kg, RBMI was 90%, testicular volume 4 ml bilaterally, penis length was 6.7 cm. Mild facial dysmorphism with global developmental delay were noticed.

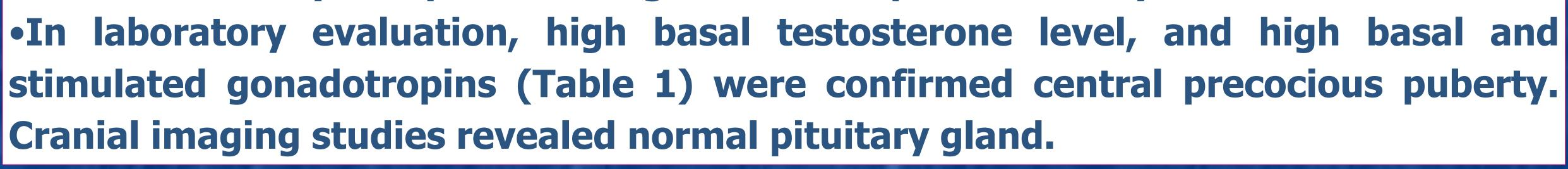

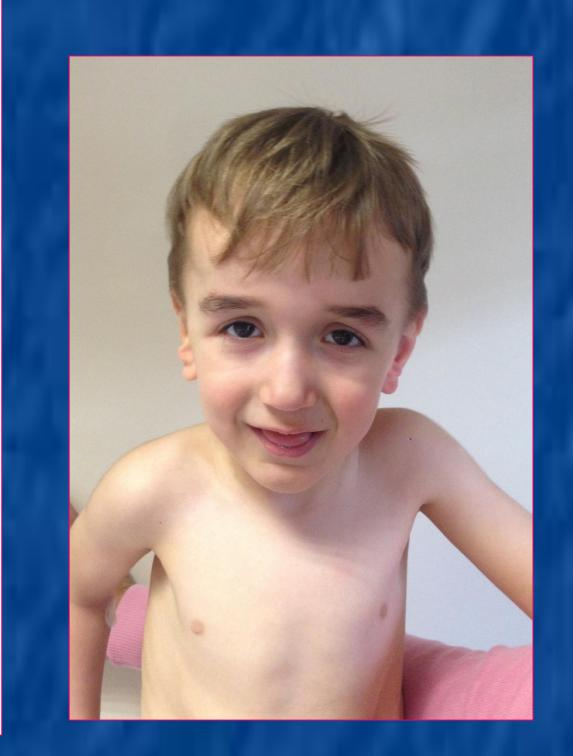

LHRH analogue at dose of 250 mcg/kg/month was started. Because the HHG axis was not controlled efficiently, the dose of LHRHa increased to 500mcg/kg/month. At the age of 2,5 years, increase of testicular volume to 8 ml and penile length to 9 cm were detected. Bone age advanced to 4.5 years. Cyproterone acetate 50 mg/day was added to treatment. With combined treatment, patient's clinical and laboratory progression was controlled.

Hormonal assessment of the patient Basal LH Peak LH Peak FSH Basal FSH Testosteron Age Bone age (mIU/ml) (mIU/ml) (mIU/ml) (ng/dl) (mIU/ml) (years) (years) Diagnosis 88 43,3* 0,6 1,56 3,65 1,02 GnRH a (250 mcg/kg/month) 6** 0.54* 67 1.28 3.52 0.39 GnRH a (500 mcg/kg/month) 0,53* 2,5 4,5 58 6,53** 1,61 0,13 **GnRH** a And cyproterone asetat * 100 µg of GnRH (gonadorelin acetate, Ferring Standard). **with leupprolid asetat stimulation

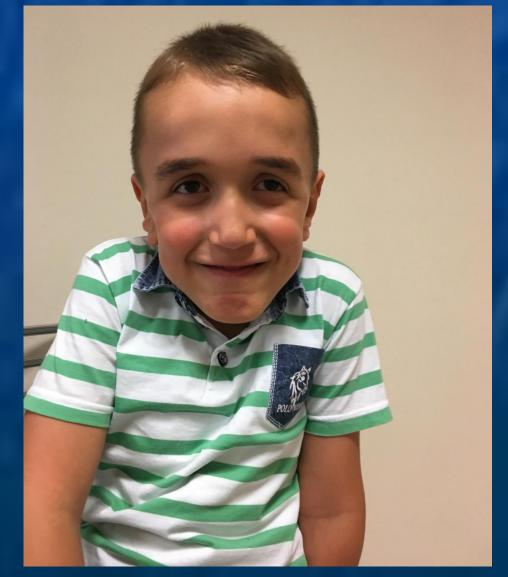

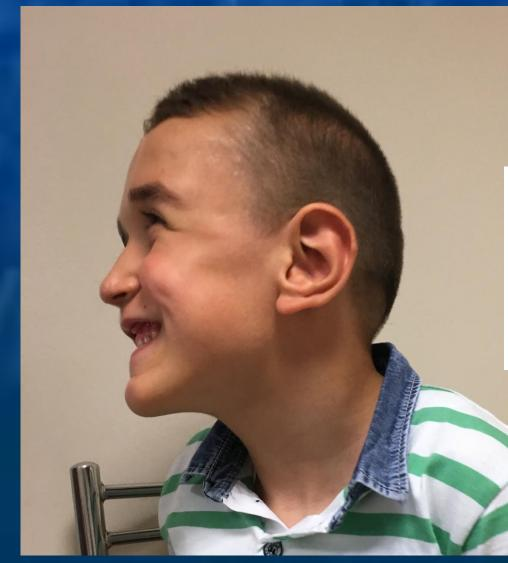

Genetic analysis of *NSD1*



No deletion



NSD1 heterozygous mutation: NM_022455.4:c.5177C>G (p.Pro1726Arg)

Conclusion: Central precocious puberty can be accompanied with Sotos syndrome, and overgrowth can be related either to syndrome itself, and precocious puberty. Treatment can also be very challenging with required high dose and combined treatment. Although we can not explain the reason of central precocious puberty in Sotos syndrome, it can be related to mutation characteristics of *NDS1*, or other underlying reasons that need to be demonstrated.









