Tolvaptan use for a suprasellar tumor case with difficulty in water and sodium management after surgery **XNo potential COI to disclose**

Tomoe Yamaguchi, Kenichi Kinjo, Shintaro Terashita, Masaaki Matsumoto, Keisuke Yoshii, Yasuhiro Naiki, Reiko Horikawa Division of Endocrinology and Metabolism, National Center for Child Health and Development, Tokyo, Japan



Introduction

- We often experience difficulties with fluid and electrolyte management after surgery for the suprasellar or pituitary tumors.
- In Japan, There are very few reports of SIADH using tolvaptan in children.
- We present a pediatric case of severe SIADH after cranial surgery

treated with tolvaptan.

The case is an 8-year-old girl with no remarkable past history. She came to our hospital with complaint of vomiting after traumatic head injury. Cranial CT scan reviewed a suprasellar tumor.

Examination

- Electrolyte levels were within normal range
- Normal hormone levels.
- Brain MRI showed a 14 x 11 x 33 mm supracellar mass, suspected as craniopharyngioma.

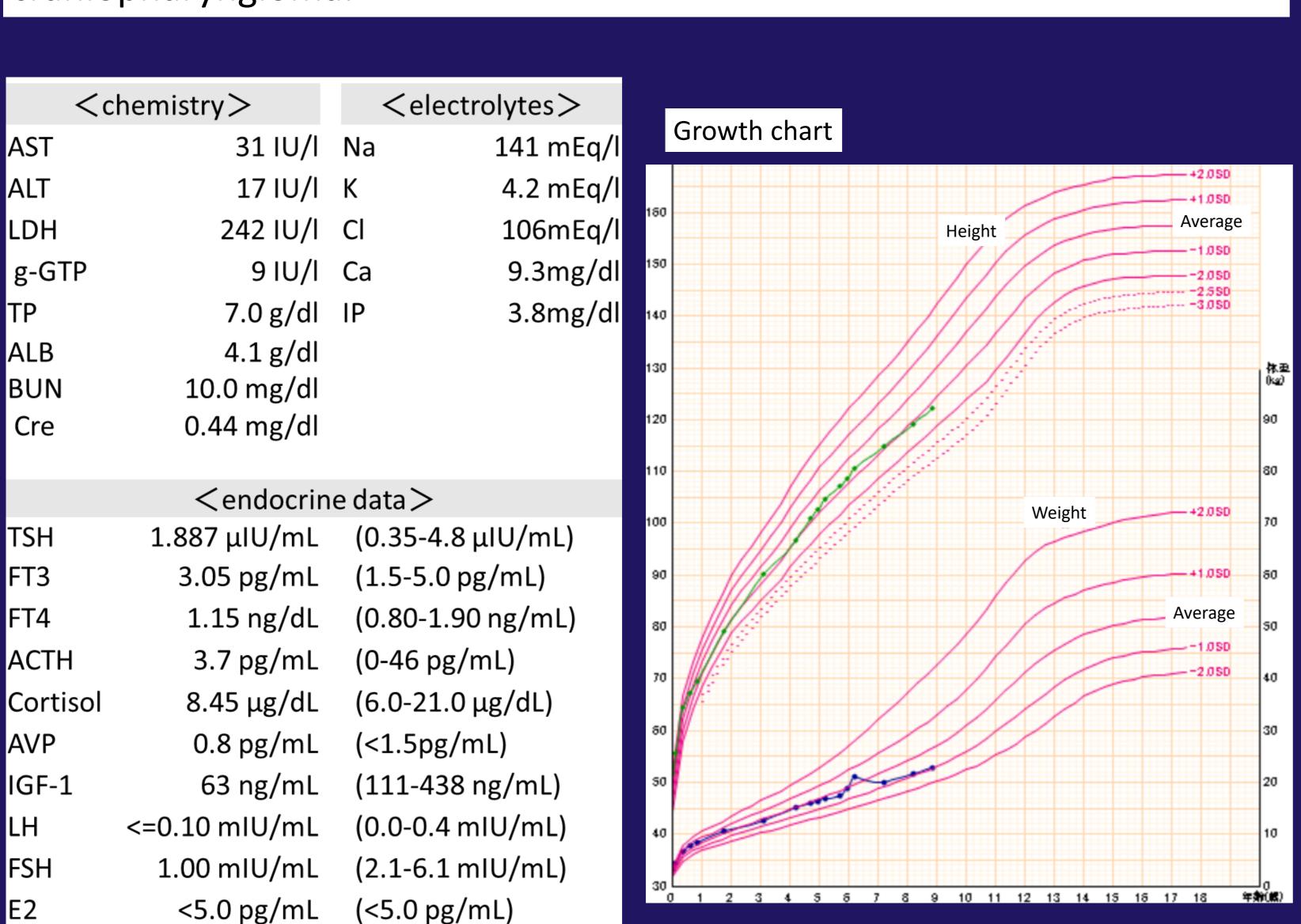

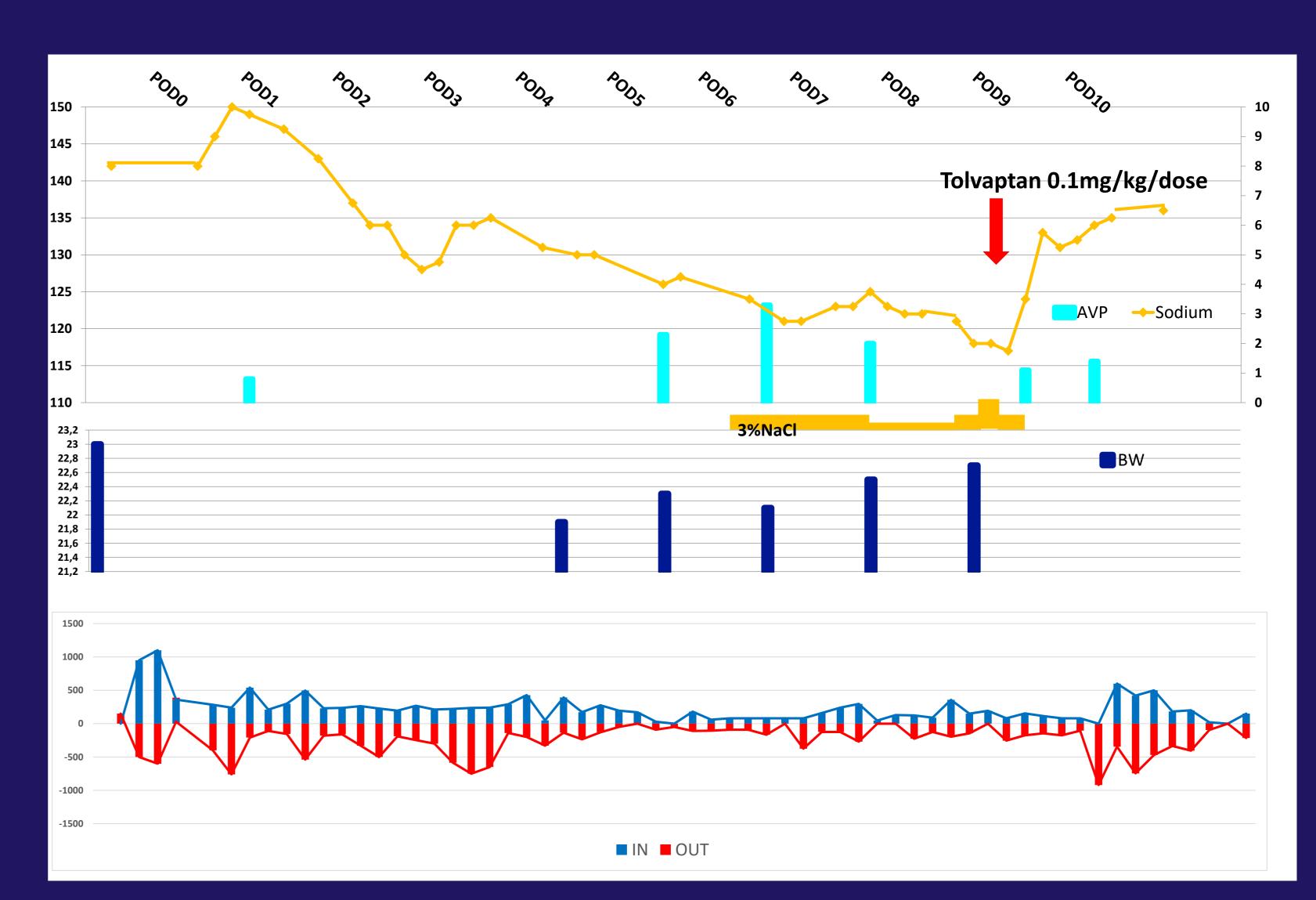

Tolvaptan was administered on day 8 after surgery. Three hours after administration, serum sodium level increased.

Discussion

In this case, it was difficult to diagnose whether the patient had either CSWS or SIADH in the postoperative acute phase.

Water overload and polyurination after surgery, post surgical DI/SIADH/CSWS phase (desalination) or can occurred concomitantly.

Thus, it was difficult to make diagnosis and chose treatment options.

In this case, 3%NaCl and water restriction did not improve hyponatremia; only tolvaptan was effective.

Relatively high AVP levels during severe hyponatremia suggested SIADH.

The use of tolvaptan promotes free water excretion and prevent the progression of hyponatremia.

Conclusion

Tolvaptan which is sodium sparing diuretics is a safe and effective treatment tool for severe SIADH in children.

References

1.Sujata E et al. Manegement of Electrolyte and Fluid Disorders after Brain Surjery for Pituitary/Suprasellar Tumors. Horm Research Pediatr 2015; 83: 293-301

2.Gerdi T et al. Tolvaptan Treatment in Chidren with Chronic Hyponatremia due to Inappropriate Antidiuretic Hormone Secretion: A report of Three Cases. J Clin Res Pediatre Endocrinol 2017; 9(3): 288-292

3.Ruban H et al. Tolvaptan use during hyperhydration in paediatric inteacranial lymphoma with SIADH. Endocrinology, Diabetes and Metabolism 2016; 2016: 16-0066

4. Daniela et al. Tolvaptan successful in treating inappropriate antidiuretic hormone secretion in infants. Acta Paediatrica. 2016; 105(7): e334-7

5.ADem Y et al. Tolvaptan Use to Treat SIADH in a Child. J Pediatr Pharmacol Ther 2018; 23(6): 494-498

6.Shinya I et al. Treatment of Hyponatremia with Tolvaptan in a Patient after Neurosurgical Treatment of a Pituitary Tumor: Case Report and Review of Literature. J neurol Surg Rep 2015; 76: e279-e281



