

# SPECTRUM OF GENITAL ABNORMALITIES IN ROBINOW SYNDROME: CASE SERIES

**Shaymaa R. Mahfouz, Iman M. Marzouk** *Pediatric Department, Alexandria University, Egypt.* 

#### INTRODUCTION

- Robinow syndrome is a rare genetic disorder inherited either in autosomal recessive or dominant patterns. It is characterized by mesomelic dwarfism, characteristic facial features, skeletal abnormalities, multiple sets of teeth and external genital abnormalities.
- In males, the characteristic pattern is micropenis with or without cryptorchidism, webbed penis or hypoplastic scrotum. In females, the anatomical defect is not always evident. There is hypoplastic clitoris and labia minora.

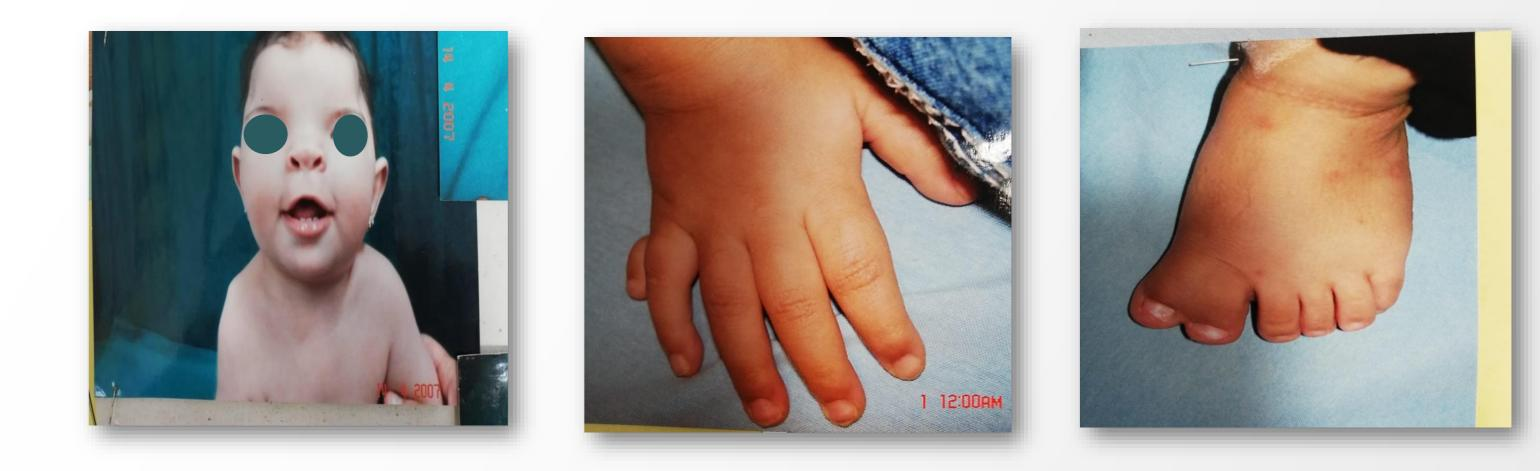

- As regard genital abnormalities, all girls had no genital abnormalities.
- Human mutation in WNT5A or ROR2 that are involved in Robinow syndrome is a candidate mechanism for cryptorchidism in many patients with that syndrome.

#### OBJECTIVES

• This work aimed at defining the spectrum of genital abnormalities as a part of the full picture of the syndrome in 11 patients with Robinow syndrome following up in Alexandria University Children's Hospital.

#### SUBJECTS & METHODS

• Eleven patients having Robinow syndrome were subjected to full history taking, detailed clinical examination and anthropometric measurements including height, weight, and head circumference. Furthermore, parents and available siblings were examined. X-ray studies, echocardiography, and chromosomal analysis, done by G-banding technique using peripheral blood sample, were performed for these patients.

However, 90.9% of boys had genital abnormalities. These anomalies were found either isolated or in combination in the form of disorder of sex development.

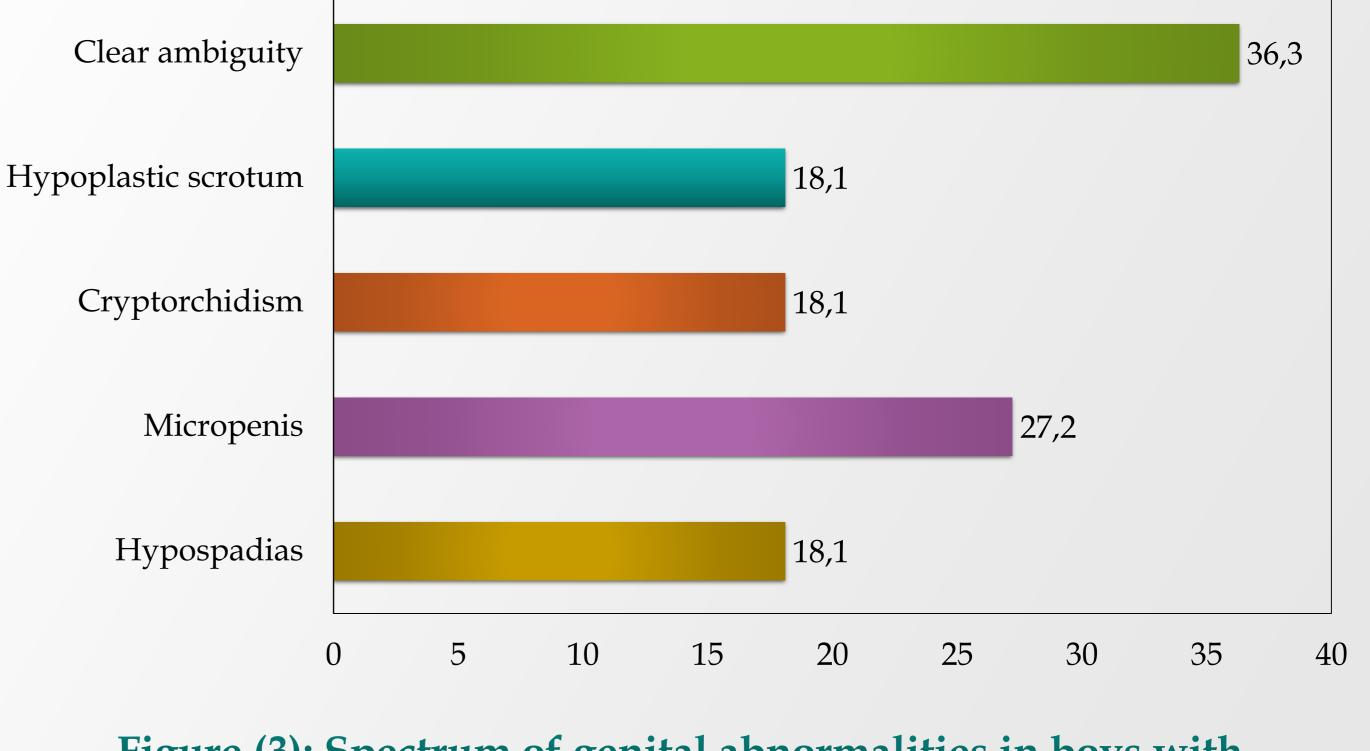

Figure (3): Spectrum of genital abnormalities in boys with Robinow syndrome

### RESULTS

• The study included 11 patients with Robinow syndrome. They included 7 boys and 4 girls. Their age ranged from 3 months to 66 months. History of consanguinity was found in 63.6% of these patients. Two patients had history of similar condition in their families.

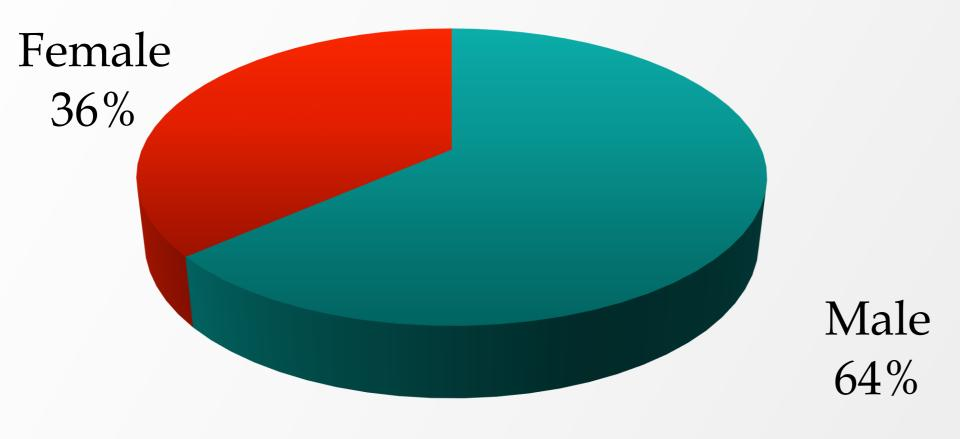

Figure (1): Gender distribution of the studied patients.



#### **Conclusions & Recommendations**

- Robinow syndrome is diagnosed based on clinical and radiological findings.
- Genital abnormalities were very evident among male population in our cohort. These abnormalities include hypospadias, micropenis, hypoplastic scrotum, cryptorchidism or ambiguous genitalia.
- Robinow syndrome is one of the rare aetiologies of disorders of sex development.

## REFERENCES

- **1.** Soman C, Lingappa A. Robinow Syndrome: A rare case report and review of literature. Int J Clin Pediatr Dent 2015;8(2):149-52.
- 2. Birgmeier J, Esplin ED, Jagadeesh KA, Guturu H, Wenger AM, Chaib H, Buckingham JA, et al. Biallelic loss-of-function WNT5A mutations in an infant with severe and atypical manifestations of Robinow syndrome. Am J Med Genet A 2018;176(4):1030-6.
- **3.** Harisis GN, Chen N, Farmer PJ, Bodemer D, Li R, Sourial M, Southwell BR, et al. WNT signalling in testicular descent: a candidate mechanism for cryptorchidism in Robinow syndrome. J Pediatr Surg. 2013 Jul;48(7):1573-7.

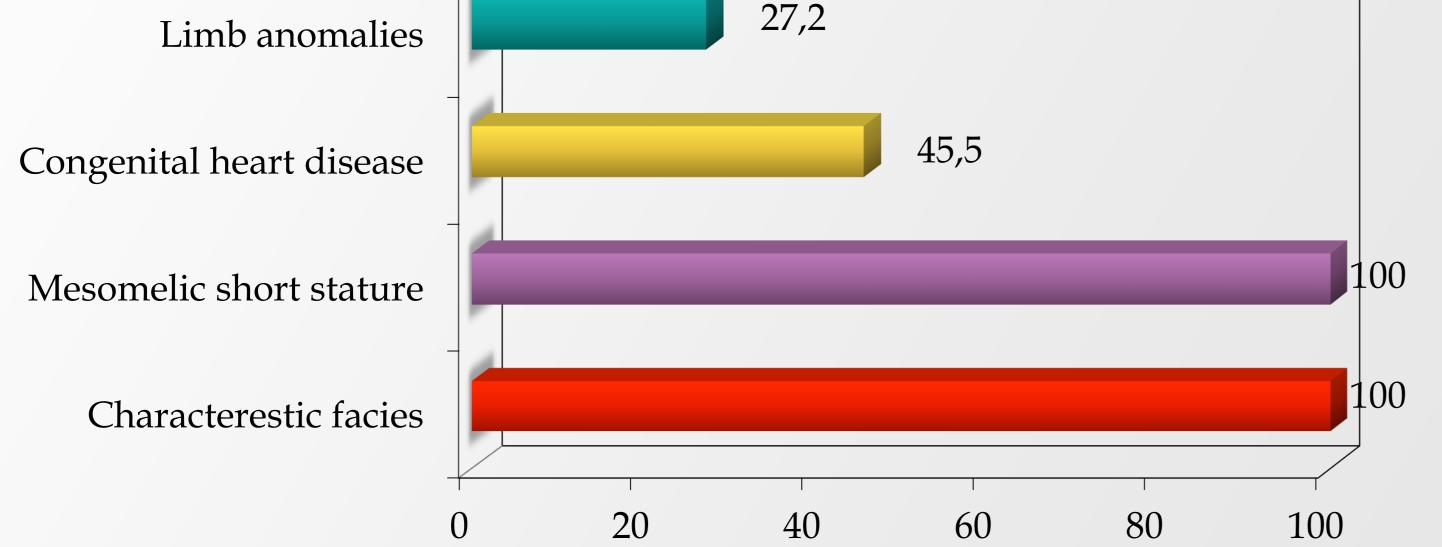

Figure (2): Physical characteristics in Robinow syndrome of the studied patients

- **4.** Mishra S, Agarwalla SK, Pradhan S. Robinow Syndrome: A Rare Diagnosis. J Clin Diagn Res. 2015 Dec;9(12):SD04-5.
- 5. Wilcox DT, Quinn FM, Ng CS, Dicks-Mireaux C, Mouriquand PD. Redefining the genital abnormality in the Robinow syndrome. J Urol. 1997;157(6):2312-4.









