CHILDHOOD THYROID CANCER AFTER RADIOIODINE THERAPY

OUIDAD BAZ, IMANE CHELGHOUM, FELLA HASBELLAOUI, LYNDA BELABAS, ANISSA KHALIFA, Z ZIANI, AHMED CHAHBOUNE, SAFIA MIMOUNI ZERGUINI

PIERRE AND MARIE CURIE CENTER, Algiers, Algeria

Introduction

Differenciated thyroid cancer (DTC) is a rare disease in children and adolescents, it concerns approximatively 1.4% of all pediatric malignancies. Papillary thyroid carcinoma (PTC) is the most common subtype of DTC in pediatric as well as in adult with necessity of radio iodine therapy after surgery.

Objectives

The aim of our study is to evaluate follow up after iodine therapy in childhood patients treated for PTC.

Methods

A cohort of children with PTC diagnosis were follow up in our clinic after surgery and for more than 03 years after the first radio iodine therapy, they were assessed with clinical examination, biochemical and radiologic assessments.

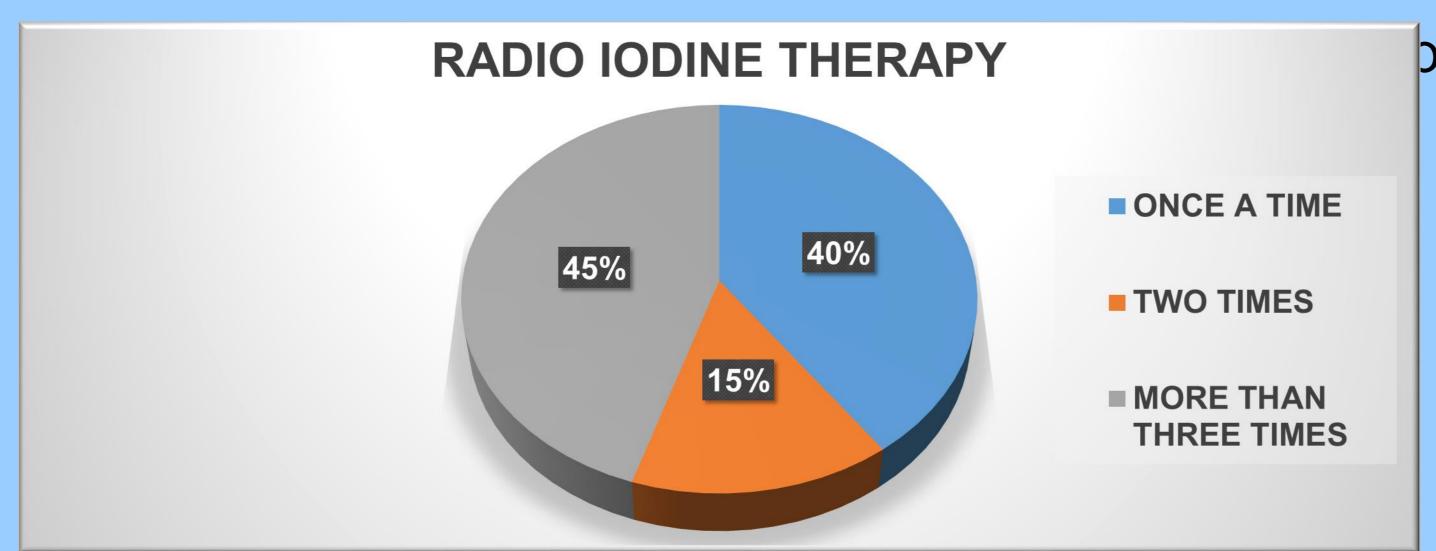

oł		Response to Initial Therapy			
			Indetermina	Biochemical	Structural
		Excellent	te	incomplete	incomplete
	Nomber of				
	patient (%)	12 (60)	0	5(25)	3(15)

Results

20 children (07 Boys and 13 girls) with age rang between 06 to 16 years, with no history of exposure to external irradiations, 15 children underwent total thyroidectomy once a time and 05 went throught twice time surgery. Lymphnodes surgery was performed in 13 cases. Radio iodine therapy with 1,8 to 3,7 GigaBq were administrate in once a time for 08 children, in two times for 03 cases, and more than three times in 09 patients. The post therapeutic scan showed iodine uptake outside the thyroid bedin 15% of the patients (lung metastases) while 85% had uptake only in the thyroid bed.

In our study 12 patients have an excellent response with indetectable thyroglobuline after more than five years of follow, whereas 05 patients have biochemical incomplete response and 03 patients present recurrence disease.

We conclude that young patients with DTC have a more aggressive clinical presentation with more frequent lymph node and distant metastasis comparing to what is usually seen in adults. The patients treated with high activities of radioactive iodine, especially children cases, should be carefully followed up during their whole lifespan.

References:

Sung et al, Dynamic Risk Stratification of Pediatric DTC, J Clin Endocrinol Metab, March 2017, 102(3):793-800.

Halac I, Zimmerman D. Thyroid nodules and cancers in children. Endocrinol Metab Clin North Am. 2005;34(3):725-744, x.

Howlader NNA, Krapcho M, Garshell J, Neyman N, Altekruse SF, Kosary CL, Yu M, Ruhl J, Tatalovich Z, Cho H, Mariotto A, Lewis DR, Chen HS, Feuer EJ, Cronin KA, eds. SEER Cancer Statistics Review, 1975-2010.. Bethesda, MD: National Cancer Institute; 2013.

Thyroid OUIDAD BAZ





