

INTRODUCTION

Testicular adrenal rest tumour (TART) is a complication in males with congenital adrenal hyperplasia (CAH). TART could lead to infertility by causing obstructive azoospermia¹. However, the prevalence, risk factors and treatment in children are not clear.

AIM

- 1) To identify the incidence of TART and risk factors in patients with classical CAH in our centre.
- 2) To study the clinical characteristics, hormonal profile, treatment interventions and outcome of patients with TART.

METHOD

Testicular ultrasound were performed in 16 patients with poorly controlled CAH (mean age 9.87 ± 3.11, range 4.67-16yrs).

Clinical characteristics, hormonal profiles and treatment were compared between patients with and without TART.

TART lesions were detected by ultrasound in 6 patients (37.5%). The lesions were bilateral in all patients, mean diameter of 0.3cm, hypoechoic in nature and scarce in vascularity. Interestingly, testicular microlithiasis was found coincidently in 1 patient. Increased frequency of testicular microlithiasis in CAH is postulated due to multifactorial cellular degeneration, which includes TART².

There was no significant difference in height SDS and BMI SDS in patients with and without TART. TARTs were detected in 60% of patients who had attained final height. Only 1 patient had palpable nodules. Clinical evaluation had as sensitivity of 16.7% when compared to ultrasonographic evaluation in our study, as majority of the lesions were small.

5 patients developed peripheral precocious puberty and 2 patients evolved into central precocious puberty. Although poor hormonal control has a pivotal role in the pathogenesis of TART, one patient developed TART despite good control. This has also been demonstrated in other studies indicating the likelihood that other factors are also involved in the pathogenesis of TART³.

All had intensified hydrocortisone regimen after detection of TART (mean dose 17mg/m²/day) for 2-4 weeks, however only two (33%) had resolution on repeated ultrasound. Our data showed a lower rate of disappearance or resolution of TART on follow up ultrasound compared to adult studies despite a 25-30% increment of hydrocortisone dosage⁴. This could be contributed by the poor compliance reported most of our patients.

Ultrasound surveillance for TART in males should be performed in childhood, especially in those with poor disease control and at peripubertal age.

Larger studies should be conducted to explore the risk factors and therapeutic modalities in TART.

TESTICULAR ADRENAL REST TUMOUR IN CHILDREN WITH CLASSICAL CONGENITAL ADRENAL HYPERPLASIA: A CASE SERIES

H.P. CHENG¹, J.S.L. WONG¹, M.S. HASSIM², N.A. MAT AMIN¹, S.T. TEOH¹, C.G. GAN¹, L.A. ANAND¹, N.M. SELVEINDRAN¹, J.Y.H. HONG¹ ¹Paediatric Endocrine unit, Putrajaya Hospital, Malaysia ²Radiology unit, Putrajaya Hospital, Malaysia

RESULTS

CONCLUSIONS

REFERENCES

- Sao Paulo Med J. 2011;**129**(5):346–51.
- 10.1210/er.2018-00258.

Fig 1: Ultrasound showed homogenous hypoechoic lesions with clear boundary on both testes.

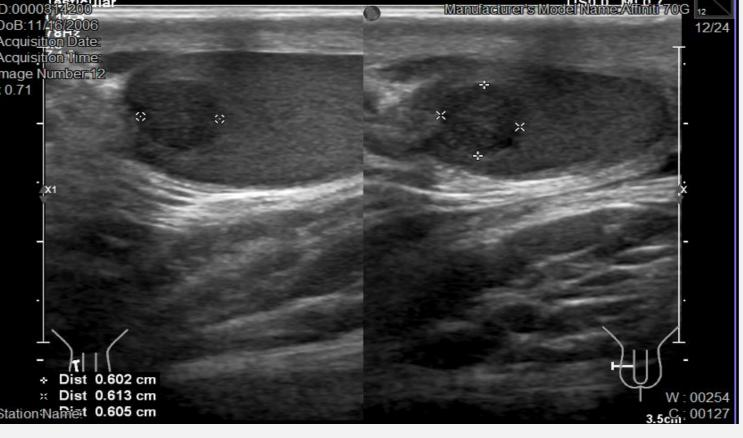

Fig 2: Coindicental bilateral microlithiasis in one patient with TART.

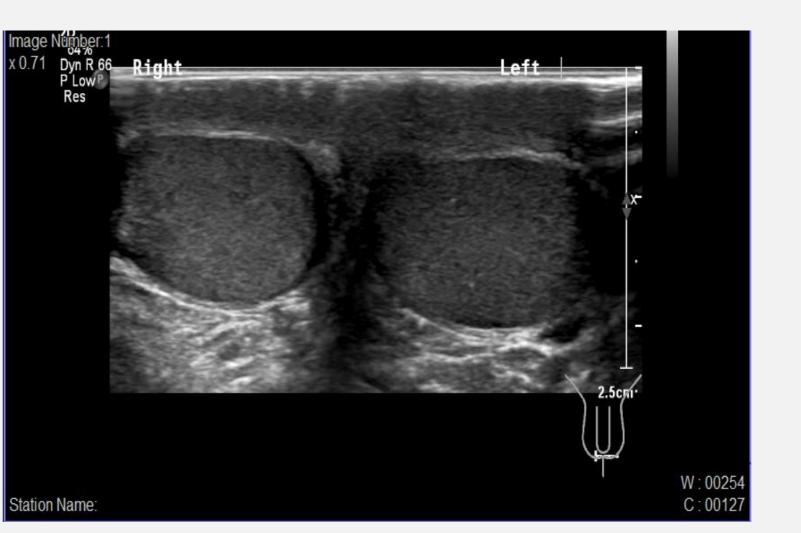

Patient	Age of CAH diagnosis, years	Age of TART diagnosis, years	17OHP (nmol/L)	Hydrocortisone dose (mg/m2/day)	Resolution of TART
1	0.09	4.67	>60.6	18.0	Yes
2	0.3	6.00	8.8	14.5	Yes
3	0.09	13.08	141.6	18.0	No
4	0.09	13.83	572.0	18.4	No
5	3.50	8.33	246.2	17.9	No
6	0.09	11.75	614.9	16.9	No

	With TART (n=6)	Without TART (n=10)	p value
Age, years	9.61 ± 3.83	10.03 ± 2.81	0.806
Weight SDS	1.29 ± 0.89	0.29 ± 1.43	0.150
Height SDS	0.76 ± 1.06	-0.24 ± 1.69	0.213
BMI SDS	1.18 ± 0.86	0.82 ± 0.98	0.471
Bone age advancement	4.89 ± 2.95	1.28 ± 3.10	0.037
170HP	322.22 ± 238.87	149.61 ± 201.20	0.143
Hydrocortisone	15.10 ± 2.42	14.14 ± 1.75	0.371

Marchini GS, Cocuzza M, Pagani R, Torricelli FC, Hallak J, Srougi M. Testicular adrenal rest tumor in infertile man with congenital adrenal hyperplasia: case report and literature review.

2. Poyrazoglu S, Saka N, Agayev A, Yekeler E. Prevalence of testicular microlithiasis in males with congenital adrenal hyperplasia and its association with testicular adrenal rest tumors. Horm Res Paediatr. 2010;73(6):443-8. doi: 10.1159/000313587.

Engels M, Span PN, van Herwaarden AE, Sweep FCGJ, Stikkelbroeck NMML, Claashsenvan der Grinten HL. Testicular Adrenal Rest Tumors: Current Insights on Prevalence, Characteristics, Origin, and Treatment. *Endocrine* Reviews, 2019; **40**: 973-987. doi:

Mazzilli R, Stigliano A, Delfino M, Olana S, Zamponi V, Iorio C, Defeudis G, Cimadomo D, Toscano Vand Mazzilli F (2019) The High Prevalence of Testicular Adrenal Rest Tumors in Adult Men With Congenital Adrenal Hyperplasia Is Correlated With ACTH Levels. Front. Endocrinol, 2019. 10:335. doi: 10.3389/fendo.2019.00335.



We would like to offer gratitude to all our patients, who took part in this study.

CONTACT INFORMATION

Paediatric Endocrine Unit, Putrajaya Hospital, Jalan P9, Presint 7, 62250 Putrajaya, Wilayah Persekutuan Putrajaya, Malaysia. Email: hpj.paedsendo@gmail.com



Pocter. Dospon

ESPE

Table 1. Clinical characteristics of patients with TART

Table 2. Patients with and without TART: Comparison of clinical characteristics

ACKNOWLEDGEMENTS



29ESPE